

## SCIENTIFIC ABSTRACTS

INTERNATIONAL PUBLICATIONS ON OSTEOBIOL® BIOMATERIALS





# Lateral access sinus lift & vertical augmentation

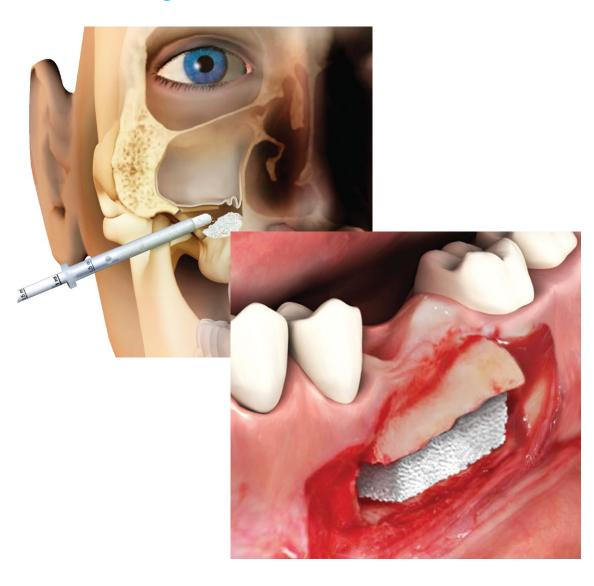







## LATERAL ACCESS SINUS LIFT & VERTICAL AUGMENTATION

055

M Esposito<sup>1</sup>
G Cannizzaro<sup>2,3</sup>
E Soardi<sup>2</sup>
R Pistilli<sup>4</sup>
M Piattelli<sup>5</sup>
V Corvino<sup>5</sup>
P Felice<sup>2</sup>

ORIGINAL ARTICLE
European Journal of Oral Implantology
2012;5(1):19-33

# Posterior atrophic jaws rehabilitated with prostheses supported by 6 mm-long, 4 mm-wide implants or by longer implants in augmented bone. Preliminary results from a pilot randomised controlled trial

#### **ABSTRACT**

The aim of this study was to evaluate whether 6 mm-long by 4 mm-wide dental implants could be an alternative to longer implants placed in bone augmented with bone substitutes in posterior atrophic jaws. In order to do this, 20 patients with bilateral atrophic mandibles and 20 patients with bilateral atrophic maxillae, having 5 to 7 mm of bone height above the mandibular canal or below the maxillary sinus, were randomised according to a split-mouth design to receive one to three 6 mm-long and 4 mm-wide implants or at least 10-mm long implants in augmented bone. The augmentation procedure consisted of an interpositional block of collagenated cancellous equine bone (OsteoBiol® Sp-Block, Tecnoss®, Giaveno, Italy) in mandibles or a mix of 100% cancellous and cortical porcine-derived collagenated bone having a particle size of 250 to 1000  $\mu$ m (OsteoBiol® Gen-Os®, Tecnoss®) in maxillary sinuses. Both sides were to be treated during the same surgical session (one side to be augmented and the other to receive short implants). Outcome measures were prosthesis and implant failures, any complication, time needed to fully recover mental nerve function (only for mandibular implants) and patient preference. There were no statistically significant differences in graft, implant or prosthesis failures, though significantly more intra- and postoperative complications occurred at grafted sites. All 20 patients treated with mandibular implants and 15 patients treated with maxillary implants preferred short implants, whereas 5 patients treated with maxillary implants described both procedures as equally acceptable. These differences were statistically significant.

#### **CONCLUSIONS**

Based on the short-term data (5 months after loading) it is possible to suggest that short implants may be as effective, if not more effective, than longer implants placed in augmented posterior jaws. It should be noted that the long-term prognosis is yet unknown and the sample size of the present and other published RCTs are still relatively small to be drawing definitive conclusions. In the Authors' opinion, "5- to 10-year post-loading data are necessary before making reliable recommendations".

**Grafted with**BONE SUBSTITUTES

OsteoBiol® Sp-Block

MEMBRANE
OsteoBiol® Evolution

OsteoBiol® Gen-Os®

PAG 142







Four mm-long versus longer implants in augmented bone in posterior atrophic jaws: 4-month post-loading results from a multicentre randomised controlled trial

#### **ABSTRACT**

In the absence of bone of adequate height, clinicians are faced with the dilemma of whether to attempt an augmentation procedure or to place shorter implants with an intra-bony length of 8 mm or less. The aim of this pilot study was to compare the outcome of single implant-supported crowns and partial fixed prostheses supported by 4 mm-long implants (test procedure), with prostheses supported by at least 10 mm-long implants (control procedure), placed in posterior jaws augmented. Augmentation consisted of interpositional blocks of collagenated cancellous equine bone (OsteoBiol® Sp-Block, Tecnoss®, Giaveno, Italy) in mandibles or the insertion of a mix of cancellous and cortical collagenated porcine-derived granular bone having a granulometry of 250 to 1000  $\mu$ m (OsteoBiol® Gen-Os®, Tecnoss®) in a lateral window below the lifted maxillary sinus membrane. The same bone substitute was also used to fill gaps between bone blocks and the surrounding mandibular bone. The grafted areas were covered with resorbable collagen membranes derived from equine pericardium (OsteoBiol® Evolution, Tecnoss®).

#### CONCLUSIONS

Four months after loading, 4 mm-long implants achieved similar results to longer implants in augmented jaws but were affected by fewer complications. The present findings suggest that short implants may be an alternative to augmentation procedures of posterior jaws at least up to 5 years after loading. Anyway, it must be underlined that the long-term prognosis of short implants is not sufficiently known and 5- to 10-year post-loading data from larger trials are necessary before being able to offer reliable recommendations.

## LATERAL ACCESS SINUS LIFT & VERTICAL AUGMENTATION

105

M Esposito<sup>1</sup> G Zucchelli<sup>2</sup> C Barausse<sup>2</sup> R Pistilli<sup>3</sup> A Trullenque-Eriksson<sup>4</sup> P Felice<sup>2</sup>

| Department of Biomaterials, The Sahlgrenska
 Academy at Göteborg University, Sweden
 | Department of Biomedical and Neuromotor
 Sciences, University of Bologna, Bologna, Italy
 | Oral and Maxillofacial Unit, San Camillo Hospital,
 Rome, Italy, Private practice, Rome, Italy
 | Folktandvården Sylte, Trallhättan, Sweden; Institute of
 Demitstry, Barts and The London School of Medicine and
 Dentistry, Queen Mary University of London, London, UK

**ORIGINAL ARTICLE**European Journal of Oral Implantology 2016;9(4):393–409

#### **Grafted** with

BONE SUBSTITUTE
OsteoBiol® Sp-Block
OsteoBiol® Gen-Os®

MEMBRANE
OsteoBiol® Evolution

PAG 145

LASL

**VER** 





## LATERAL ACCESS SINUS LIFT & VERTICAL AUGMENTATION

129

C Bolle<sup>1</sup> P Felice<sup>2</sup> C Barausse<sup>2</sup> V Pistilli<sup>3</sup> A Trullenque-Eriksson<sup>4</sup> M Esposito<sup>5</sup>

| Dental faculty, Team glass and ceramic, UMR CNRS 6226, Institute of Chemical Sciences, University Rennes 1, Rennes, France; Hospital Practitioner, University Dental Hospital, Unit of Periodontology and Oral Surgery, Rennes, France 2 | Department of Biomedical and Neuromotor Sciences, Unit of Periodontology and Implantology, University of Bologna, Bologna, Italy 3 | Private Practice, Rome, Italy 4 | Folktandvárden Sylte, Trall-hättan, Sweden, Institute of Dentistry at the Barts & The London School of Medicine & Dentistry, Queen Mary, London, UK 5 | Department of Biomaterials, The Sahlgrenska Academy at Göteborg University, Sweden

ORIGINAL ARTICLE
European Journal Of Oral Implantology
2018;11(1):31-47

#### **Grafted** with

BONE SUBSTITUTE
OsteoBiol® Sp-Block
OsteoBiol® Gen-Os®

MEMBRANE
OsteoBiol® Evolution

PAG 146

#### 4 mm long vs longer implants in augmented bone in posterior atrophic jaws: 1-year post-loading results from a multicentre randomised controlled trial

#### **ABSTRACT**

In case of a residual vertical bone height less than 8.0 mm, when it is necessary to use dental implants in order to replace missing teeth, clinicians must decide if it is better to perform an augmentation produce or to place short implants. The aim of this trial was to evaluate whether 4.0 mm short dental implants could be an alternative to augmentation with xenografts in the maxilla and placement of at least 10.0 mm long implants in posterior atrophic jaws. In the augmentation procedures, the atrophic jaws were augmented either with mandibular interpositional collagenated block of cancellous equine bone (OsteoBiol® Sp-Block, Tecnoss®, Giaveno, Italy) or with a mixture of cancellous and cortical collagenated porcine-derived granular bone (OsteoBiol®, Gen-Os®, Tecnoss), placed through a lateral window below the lifted maxillary sinus epithelium. The grafted areas were covered with resorbable collagen membranes derived from equine pericardium (fine 30 mm × 30 mm, OsteoBiol® Evolution, Tecnoss®). This study tested the null hypothesis that there were no differences in the clinical outcomes between the two procedures against the alternative hypothesis of a difference. Outcome measures were prosthesis failure, implant failure, any biological or prosthetic complications, peri-implant marginal bone levels changes. The follow-up was 1 year after initial loading. There were no statistically significant differences in implant failures or prostheses failures. Significantly more complications occurred at augmented sites: six patients in the short implant group were affected by six complications vs 18 patients from the augmented group with 24 complications.

#### **CONCLUSIONS**

One year after loading, 4.0mm long implants achieved results similar to longer implants in augmented jaws, but were affected by fewer complications. Based on the results, Authors concluded that "short implants might be a preferable choice to bone augmentation, especially in mandibles, since the treatment is less invasive, faster, cheaper and associated with less morbidity. However, 5 to 10 years post-loading data from larger trials are necessary before being able to produce reliable recommendations".





#### LATERAL ACCESS SINUS LIFT & **VERTICAL AUGMENTATION**

135

R Pistilli<sup>1</sup> P Felice<sup>2</sup> G Cannizzaro<sup>3</sup> M Piattelli<sup>4</sup> V Corvino<sup>4</sup> C Barausse<sup>2</sup> J Buti<sup>5</sup> E Soardi<sup>2</sup> M Esposito<sup>6</sup>

1 | Oral and Maxillofacial Unit, San Filippo Neri 1 | Oral and Maxillotacial Unit, San Filippo Neri
Hospital, Rome, Italy
2 | Department of Periodontology and Implantology,
University of Bologna, Bologna, Italy
3 | Private practice, Pavia, Italy
4 | Department of Medical, Oral and
Biotechnological Sciences, University G. D'Annuzio,
Chiefi-Pescara, Italy
5 | School of Dentistry, The University of Manchester, University of Manche Manchester, UK
6 | Department of Biomaterials, The Sahlgrenska
Academy at Göteborg University, Göteborg, Sweden

ORIGINAL ARTICLE European Journal Of Oral Implantology 2013;6(4):359-372

**Grafted** with

BONE SUBSTITUTE OsteoBiol® Sp-Block OsteoBiol® Gen-Os

**MFMBRANE** OsteoBiol® Evolution

PAG 148

### Posterior atrophic jaws rehabilitated with prostheses supported by 6 mm long 4 mm wide implants or by longer implants in augmented bone. One-year post-loading results from a pilot randomised controlled trial

#### **ABSTRACT**

Insufficient bone height is a problem for an adequate implant placement in atrophic jaws. In these cases, the alternatives are to use short implants or to place longer implants after bone augmentation. As there are few short-term randomised controlled trials comparing the effectiveness of prostheses supported by short implants with those supported by longer implants placed in augmented bone, the aim of this trial was to evaluate whether 6 mm long by 4 mm wide dental implants could be an alternative to implants at least 10 mm long placed in bone augmented with bone substitutes in posterior atrophic jaws. A total of 20 patients with bilateral atrophic mandibles and 20 patients with bilateral atrophic maxillae, were randomly allocated according to a split-mouth design to receive one to three 6 mm long and 4 mm wide implants, or implants at least 10 mm long in augmented bone. The augmentation procedure consisted in the insertion of an interpositional block of collagenated cancellous equine bone (OsteoBiol® Sp-Block, Tecnoss®, Giaveno, Italy) in mandibles or a mix of cancellous and cortical porcine-derived collagenated bone having a granulometry of 250 to 1000 μm (Osteo-Biol® Gen-Os®, Tecnoss®) in maxillary sinuses. The grafted areas were covered with a collagen resorbable barrier (Fine 30 × 30 mm, OsteoBiol® Evolution, Tecnoss®) derived from equine pericardium. At mandibular grafted sides, implants were placed 3 months after augmentation, whereas implants were inserted in maxillae simultaneously to sinus lift procedures. Outcome measures were prosthesis and implant failures, any complication and radiographic peri-implant marginal bone level changes. All maxillary implants and prostheses were successful, whereas 2 mandibular prostheses could not be placed on implants at least 10 mm long due to graft failures. There were no statistically significant differences in implant and prosthesis failures, though significantly more complications occurred at grafted sites in mandibles, but not in maxillae. Patients with mandibular 6 mm-long implants lost an average of 1.05 mm of peri-implant bone at 1 year and patients with mandibular implants at least 10 mm long lost 1.07 mm, with a statistically significant difference. Patients with maxillary 6 mm-long implants lost an average of 1.02 mm of peri-implant bone at 1 year and patients with maxillary implants at least 10 mm long lost 1.09 mm, with a statistically significant difference. There were no statistically significant differences in bone level changes up to 1 year between 6 mm and at least 10 mm-long implants in both jaws.

#### CONCLUSIONS

Based on the results, the Authors concluded that "Short implants might be a preferable choice to bone augmentation, especially in posterior mandibles since the treatment is faster, cheaper and associated with less morbidity. However, 5 to 10 years post-loading data from larger trials are necessary before being able to produce reliable recommendations".





## **OsteoBiol**

Posterior atrophic jaws rehabilitated with prostheses supported by 6 mm long × 4 mm wide implants or by **implants** in augmented bone. longer post-loading results from a randomised controlled trial

#### **ABSTRACT**

The aim of this trial was to evaluate whether 6 mm long by 4 mm wide dental implants could be an alternative to implants at least 10 mm long placed in bone augmented with bone substitutes in posterior atrophic jaws. A total of 20 patients with bilateral atrophic mandibles and 20 patients with bilateral atrophic maxillae, were randomly allocated according to a split-mouth design to receive one to three 6 mm long and 4 mm wide implants, or implants at least 10 mm long in augmented bone. The augmentation procedure consisted in the insertion of an interpositional block of collagenated cancellous equine bone (OsteoBiol® Sp-Block, Tecnoss®, Giaveno, Italy) in mandibles or a mix of cancellous and cortical porcine-derived collagenated bone having a granulometry of 250 to 1000 μm (OsteoBiol® Gen-Os®, Tecnoss®) in maxillary sinuses. The grafted areas were covered with a collagen resorbable barrier (Fine  $30 \times 30$  mm, OsteoBiol® Evolution, Tecnoss®) derived from equine pericardium. At mandibular grafted sides, implants were placed 3 months after augmentation, whereas implants were inserted in maxillae simultaneously to sinus lift procedures. Outcome measures were prosthesis and implant failures, any complication and radiographic peri-implant marginal bone level changes. At the 3-year post-loading follow-up two short maxillary implants affected by peri-implantitis failed together with their prosthesis vs three mandibular prostheses that could not be placed on implants at least 10 mm long due to graft failures. There were no statistically significant differences in implant and prosthesis failures. In total, 18 complications occurred in 13 patients at augmented sites vs four complications in three patients with 6 mm long implants. Significantly more complications occurred at grafted sites in mandibles, but not in maxillae. In mandibles, patients with 6 mm long implants lost an average of 1.25 mm of periimplant bone at 3 years vs 1.54 mm in patients with implants of at least 10 mm long, with a statistically significant difference. In maxillas, patients with 6 mm-long implants lost an average of 1.28 mm of peri-implant bone at 3 years vs 1.50 mm in patients with implants of at least 10 mm long, with a statistically significant difference.

#### **CONCLUSIONS**

Three-year post-loading data indicate that 6 mm long implants achieved similar (in the maxilla) if not better (in the mandible) results than longer implants placed in augmented bone and, consequently, short implants might be a preferable choice to bone augmentation, especially in posterior mandibles. Anyway, in the Authors' opinion, "5 to 10 years' post-loading data from larger trials are necessary before being able to produce reliable recommendations".

#### LATERAL ACCESS SINUS LIFT & **VERTICAL AUGMENTATION**

136

P Felice<sup>1</sup> C Barausse<sup>1</sup> V Pistilli<sup>2</sup> M Piattelli<sup>3</sup> DR Ippolito<sup>1</sup> M Esposito<sup>4</sup>

- | Department of Biomedical and Neuromotor Sciences, Unit of Periodontology and Implantology, University of Bologna, Bologna, Italy
   | Private practice, Rome, Italy
   | Popartment of Medical, Oral and
  Biotechnological Sciences University G. D'Annunzio,
  Chieti-Pescara, Italy
   | Department of Biomaterials, The Sahlgrenska
  Academy at Göteborg University, Göteborg, Sweden

ORIGINAL ARTICLE

European Journal Of Oral Implantology 2018;11(2):175-187

#### **Grafted with**

**BONE SUBSTITUTE** OsteoBiol® Sp-Block OsteoBiol® Gen-Os®

MEMBRANE OsteoBiol® Evolution

**VER**